Chronic Desquamative Gingivitis: A Case Report

Kousain Sehar¹, Nadia Irshad², Navneet Kour¹, Mir Tabish Syeed³, Burhan Altaf Misgar⁴, Manju Verma², Hilal Ahmad Hela⁵

¹MDS Dept of Periodontology and Implantology, BRS Dental College and Hospital Sultanpur Panchkula.

²MDS Dept of Paedontics and Preventive Dentistry, BRS Dental College and Hospital Sultanpur Panchkula.

³MDS Dept of Paedontics and Preventive Dentistry, Swami Devi Dayal Hospital and Dental College, Barwala, Panchkula.

⁴MDS Dept of Paedontics and Preventive Dentistry, Guru Nanak Dev Dental College and Research Institute, Sunam, Punjab.

⁵MDS Dept. of Prosthodontics, Govt Dental College and General Hospital, Srinagar.

Corresponding Author: Navneet Kour

ABSTRACT

Desquamative gingivitis is a type of gingival keratinization disorder, characterized by chronic desquamative ulceration. erosions edematous erythema of the free and attached gingiva. Desquamative gingivitis has been known to be refractory in treatment and only a few cases have been reported. Various etiologic factors are present for the appearance of such lesions. Despite of considering etiology, treatment is often provided by systemic or topical corticosteroids. Since the cause of this condition is still unclear, symptomatic therapy remains the mainstay of treatment. Here, presenting the case of a patient who had moderate periodontitis with chronic desquamative gingivitis.

Keywords: Corticosteroids, Desquamative, Erythema, Periodontitis

INTRODUCTION

Although first recognized and reported in 1894 by Tomes and Tomes, the term *chronic desquamative gingivitis* was coined in 1932 by Prinz¹ to describe a peculiar condition characterized by intense erythema, desquamation, and ulceration of the free and attached gingiva.¹ It is seen mainly in adults, especially women, although rare cases have been observed in children². Oral lichen planus, mucous membrane pemphigoid and pemphigus vulgaris have emerged as most common

causes for desquamative gingivitis. It may occur due to aging, abnormal response to bacterial plaque, allergy, idiopathic, chronic infections, autoimmune diseases or idiopathic¹

Patients may be asymptomatic, however, when symptomatic, their complaint ranges from mild burning sensation to an intense pain. Approximately 50% of desquamative gingivitis cases are localized to gingiva, although involvement of the gingiva and intraoral/extraoral sites are not uncommon.

Initially, the cause of this condition was not clear with a variety of possibilities that had been suggested. Etiologic factors have been considered which includes estrogen deficiency, hypothyroidism and nutritional deficiencies. However, Foss, Glickman and Smulow³ considered the disease to be primarily a degenerative process. In 1953 Glickman, speculated that desquamative gingivitis chronic represent a manifestation of several disease processes. While he favored an endocrine etiology, he thought that the condition might be a variant of chronic mucous membrane pemphigoid or bullous lichen planus. Because most of the cases were diagnosed in women in the fourth- fifth decades of life (but desquamative gingivitis may occur as early as puberty or as late as the seventh or eighth decades), a hormonal derangement was suspected. However, in 1960 McCarthy

and colleagues suggested that desquamative gingivitis was not a specific disease entity, but a gingival response associated with a variety of conditions. This concept was supported by further numerous immunopathologic studies. They also proposed a classification of desquamative gingivitis based on etiologic considerations: Dermatoses, Hormonal influences, Abnormal responses to irritation, Chronic infections and Idiopathic causes. Among manifest desquamative dermatoses as gingivitis, the authors included benign mucous membrane pemphigoid (now often called cicatricial pemphigoid), pemphigus and lichen planus. Some reports have suggested that psoriasis also may manifest as desquamative gingival lesions.

diseases The that can desquamative gingivitis can be classified into categories: immunological (autoimmune or auto-immune like) and idiopathic. Immunological diseases causing desquamative gingivitis include erosive lichen planus, lichenoid mucositis, benign mucous membrane pemphigoid, pemphigus vulgaris, paraneoplastic pemphigus, linear IgA disease, and bullous pemphigoid. Idiopathic lesions are probably autoimmune mediated, and may be caused by chronic bacterial, fungal, and viral infections, or other factors capable of causing chronic irritation and inflammation. The current classification system periodontal diseases and conditions includes non plaque induced gingival disorders and manifestations of systemic conditions. The mucocutaneous disorders e.g., lichen planus, pemphigoid, pemphigus erythema multiforme, erythematosus, drug induced lesions and others are listed in this subgroup together with allergic reactions to dental materials, foods, and other substances for topical application.

The advent of clinical and laboratory parameters revealed that approximately 75% of desquamative gingivitis cases have a dermatologic genesis. Cicatricial pemphigoid and lichen planus account for

over 95% of the dermatologic cases. However. other mucocutaneous autoimmune conditions such as lupus erythematosus, pemphigoid, bullous pemphigus dermatitis herpetiformis, vulgaris, linear immunoglobulin A (IgA), and chronic ulcerative stomatitis can clinically manifest as desquamative gingivitis.

Other conditions considered in the differential diagnosis of desquamative gingivitis are chronic bacterial, fungal, and viral infections, as well as reactions to medications, mouthwashes, and chewing gum. Although less common, Crohn's disease, sarcoidosis, some leukemias, and even factitious lesions have also been reported to clinically present as desquamative gingivitis.

Therefore it is of paramount importance to ascertain the identity of disease responsible for desquamative gingivitis to establish an appropriate therapeutic approach and management. To achieve this goal, the clinical examination has to be coupled with a thorough history, routine histologic immunofluorescent studies. It should be mentioned, however, that despite this cause diagnostic approach, the of desquamative gingivitis cannot be elucidated in up to one third of the cases.

CASE REPORT

51-year-old female patient A reported the Department of Periodontology, BRS Dental College & Hospital, Panchkula, having complaint of burning sensation in lower posterior gingiva since 9 months which on having spicy aggravates beverages. On examination, red, linear, diffused patches were noticed on the buccal marginal gingiva with involvement attached gingival showing signs desquamation. (Fig 1) Limitation of oral function and speech difficulties due to pain was also reported by the patient. Nonsignificant dental and medical history was given was given by the patient. Patient had a habit of tobacco chewing, 3-4 times in a day since last 10 years but she had quitted her habit 3 yrs back. She has also given a history of change in tooth paste a year back which was continued by her for 6 months and again she shifted to her regular tooth paste. Due to the discontinuation of the tooth-paste, the appeared desquamated lesion didn't healed. Exact etiology for the appearance of desquamated lesions in this patient was not identified. After obtaining written consent, an incisional gingival biopsy was taken from mandibular posterior histopathological region for the examination. The hematoxylin & eosin (H & E) stained tissue showed clefts at the subepithelium with underlying connective tissue showing bundles of collagen fibers arranged haphazardly along with fibroblast & small foci of inflammatory cells. (Fig.2). epithelium clefts were suggestive of desquamative lesions. Thorough oral prophylaxis (scaling & polishing) was done. Patient was advised to rinse her mouth with 0.2% chlorhexidine mouthwash, enforced to do modified bass technique for brushing her teeth & also was asked to maintain good oral hygiene. Topical application of steroid (0.1% Triamcinolone acetonide) twice in a day for three weeks was prescribed. Lesions

did not show any improvement clinically with topical steroids application in the follow up visits (Figure:3)

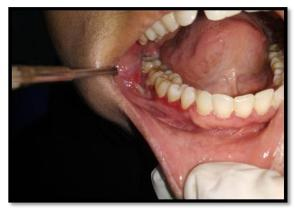

 $\begin{tabular}{ll} Figure: 1 & Desquamative & gingivitis & in & mandibular & posterior \\ region & & & \\ \end{tabular}$

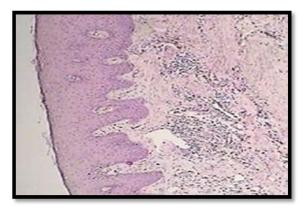

Figure:2 H & E stained tissue for histopathological examination

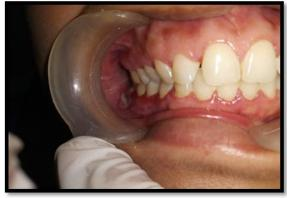

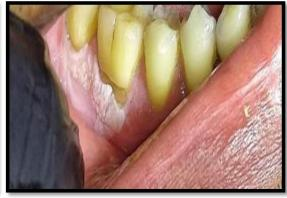

Figure:3 Appearance of desquamative gingival lesions in mandibular region after steroid therapy

DISCUSSION

Desquamative gingivitis is only a clinical term that describes a peculiar clinical picture. This term is not a diagnosis per se and once it is rendered, a series of laboratory procedures should be used to arrive to a final diagnosis. Thus the success

of any given therapeutic approach depends on the re-inforcement of an appropriate final diagnosis. The following represents a systematic approach to elucidate the disease triggering desquamative gingivitis. Differential diagnosis of multiple oral ulcers may include aphthous ulcers major, erosive lichen planus, mucous membrane pemphigoid, pemphigus vulgaris, acute necrotizing ulcerative gingivitis, allergies, acute herpetic gingivostomatitis, and erythema multiforme.⁴

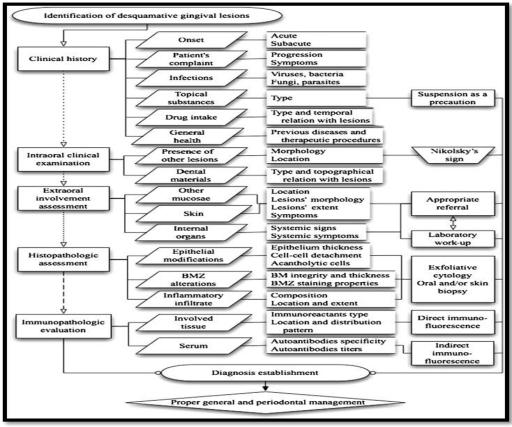

Figure:4 Representing identification of gingival lesions

Desquamative gingivitis is entirely common disorder in which the gingiva is desquamated. Chronic soreness commonly seen and intake of spicy foods further worsen the condition. Erythematous gingiva with loss of stippling, extends apically from the gingival margins to the alveolar mucosa is frequent. Severity may range from mild, almost insignificant small patches to widespread erythema with appearance. Occasionally, such glazed lesions may occur in the absence of plaque¹. Sometimes bacterial contact allergic reactions to various oral hygiene products have also been reported in desquamative gingivitis patients². But oral mucosa is less commonly prone to contact allergic reactions, when compared to skin, though the latter is exposed to a wide variety of antigenic stimuli⁴. The therapeutic approaches to desquamative gingivits are

based on expert opinion rather than evidence. Several empirical treatment methods have been reported (Carrozzo & Gandolfo, 1999; Chan et al., 2002; Endo et al., 2008b; Fatahzadeh et al., 2006; Kirtschig et al., 2003; Lamey et al., 1992; Motta et al., 2009; Nisengard, 1996; Nisengard & Levine, 1995). Treatments are available in the form of systemic or topical steroids, antimetabolites (cyclophosphamide, azathioprine, mycophenolate mofetil, methotrexate), antibiotics (tetracyclines), and dapsone immunoglobulins, intravenous plasmapheresis, and Low level laser therapy which causes pain relief and accelerates regeneration of damaged tissues.. Treatment desquamative gingivitis requires elimination or control of local irritants. Rough restorations, illfitting dentures, traumatic oral hygiene procedures, and

dysfunctional oral habits should corrected⁵. In most of the cases, such lesions are successfully managed with topical corticosteroids combined with effective plaque control^{6,7}. Plaque accumulation itself acts as a stimulus for worsening the condition of desquamative gingivitis, but the plaque itself does not cause such lesions. Patient with desquamative gingivitis are unable to maintain a proper oral hygiene due to unbearable pain. Therefore, their oral hygiene is likely to be ineffective, making it difficult to treat this condition. Lack of correct oral hygiene and the accumulation of plaque may increase the long-term risk for plaque-induced periodontal diseases along with desquamative gingivitis.8

Clinical Examination:

Recognition of pattern of distribution of the lesions (i.e., focal or multifocal, with or without confinement to the gingival tissues) provides leading information to begin the formulation of a differential diagnosis. A clinical maneuver such as Nikolsky's sign offers insight into the plausibility for the presence of any vesiculobullous lesions.

Biopsy:

Given the extent and number of lesions that may be present in a given individual, an incisional biopsy is the best alternative to begin the microscopic and immunological evaluation. An important consideration is selection of the biopsy site. Once the tissue is excised from the oral cavity, the specimen can be bisected and

then submitted for microscopic examination. Buffered formalin (10%)should be used to fix the tissue for conventional hematoxylin and eosin (H&E) evaluation. Michell's buffer (ammonium sulfate buffer, pH 7.0) is used as transport solution for immunofluorescent assessment.. However, there are notable exceptions such as in lichen planus and subacute lupus erythematosus where only the lesional tissue will exhibit the corresponding immunologic markers.

Microscopic Examination:

Approximately 5-µm sections of formalin-fixed, paraffin embedded, tissue stained with conventional H&E are obtained for light microscopy examination.

Immunofluorescence:

For direct immunofluorescence. unfixed frozen sections are incubated with a variety of fluorescein-labeled, anti-human serum (anti-IgG, anti-IgA, anti-IgM, antifibrin and anti-C3). With indirect immunofluorescence, unfixed frozen sections of oral or esophageal mucosa from an animal such as a monkey are first incubated with the patient's serum to allow attachment of any serum antibodies to the mucosal tissue. The tissue is then incubated with fluorescein-labeled antihuman serum (anti-IgG, anti-IgA, anti-IgM, anti-fibrin, and anti-C3). Immunofluorescence tests are positive if a fluorescent signal is observed either in the epithelium, its associated basement membrane or in the underlying connective tissue.

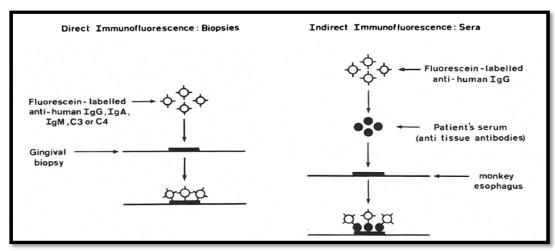

Figure:5 Direct/indirect immunofluorescence

CONCLUSION

The management of desquamative gingivitis is challenging because lesions reoccur after it goes into remission.

REFERENCES

- 1. Shamimul Hasan, Desquamative gingivitis A clinical sign in mucous membrane pemphigoid: Report of a case and review of literature, Jornal of Pharmacy & Bioallied Sciences, 6(2), 2014, 122–126.
- Hiroyasu Endo and Terry D. Rees, Diagnosis and Management of Desquamative Gingivitis, Gingival Diseases

 Their Aetiology, Prevention and Treatment, www.intecopen.com, 171-188.
- 3. Glikman I, Smulow JB. Chronic desquamative gingivitis: Its nature and treatment. J Periodontol 1964;35:397-405
- 4. Baljeet Singh, Alka Sharma, and Avnika Garg, Herbal oral gel induced contact stomatitis along with desquamative gingivitis due to a coloring agent, Journal of Indian Society of Periodontology, 19(5), 2015, 569–572.

- 5. Fatahzadeh, M., Radfar L., and Sirois, D.A., Dental care of patients with autoimmune vesiculobullous diseases: case reports and literature review, Quintessence International, 37(10), 2006 Nov-Dec, 77-87.
- 6. Endo H., Rees T D, Kuyama K, Matsue M, and Yamamoto H, Successful treatment using occlusive steroid therapy in patients with erosive lichen planus: a report on 2 cases, Quintessence International, 39(4), 20008 April, 162-172.
- 7. Guiglia R, Di Liberto C, Pizzo G, Picone L, Lo Muzio L and Gallo P D, A combined treatment regimen for et al. gingivitis in patients with oral lichen planus, Journal of Oral Pathology & Medicine, 36(2), 2007 February, 110-116.
- 8. Pradeep A.R, Manojkumar S.T, and Arjun R, Pemphigus vulgaris with significant periodontal findings: a case report, Jornal of the California Dental Association, 38(5), 2010 May, 343-346

How to cite this article: Sehar K, Irshad N, Kour N et.al. Chronic desquamative gingivitis: a case report. International Journal of Science & Healthcare Research. 2020; 5(2): 289-294.
