# Leech Bite and Lymphangitis: An Unknown or Under-Reported Entity?

Dr Arun Kumar M<sup>1</sup>, Dr Jebin Joseph<sup>2</sup>

<sup>1</sup>Surgical Specialist, 178 Military Hospital, Gangtok, Sikkim <sup>2</sup>Surgical Specialist, INHS Sanjivani, Cochin, Kerala

Corresponding Author: Dr Jebin Joseph

## ABSTRACT

**Background:** Lymphangitis following leech bite is an under-reported entity. Infectious complications following medicinal leeching have been documented in literature with rates varying between 2.4% to 20%. Infections are the most common cause of lymphangitis, even though a variety of other etiologies have also been cited in literature.

**Methods:** An observative study of five patients who was admitted to a peripheral surgical center during nine months period from August 2018 to April 2019 was carried out and an analysis with respect to their clinical presentation, laboratory parameters and treatment modality undertaken has been documented.

**Results:** Five patients who sustained leech bite followed by lymphangitis were included in the study. The mean age of the patients was 35.6 The symptoms reported years. were erythematous streak over the skin from the site of leech bite extending proximally, pain, fever and lymphadenopathy. The laboratory parameters were normal except one who had leukocytosis. The treatment modality advocated  $2^{nd}$ generation intravenous or oral was cephalosporins along with analgesics and supportive treatment. All of them were discharged after five days of antibiotic therapy when they were asymptomatic.

**Conclusion:** Though lymphangitis following leech bite is an under-reported entity, the cause of the same in wild has to be studied in detail with respect to isolation of the offending pathogen. The same may prove beneficial in areas of leech infestation where this entity must be more common and a standard treatment modality as well as precautionary measures can be formalized.

*Keywords:* Leech, Lymphangitis, Lower limb, Leeching, Vector

## **INTRODUCTION**

Lymphangitis refers to an inflammation of the lymphatic ducts at the cutaneous as well as subcutaneous tissue.<sup>[1]</sup> The plethora of etiologies include bacterial and fungal infections, secondary to malignancies, allergen-related, bug-bites, in extremities following trauma and rarely due photodermatitis. The classical to presentation is a rash associated with sensitivity along the line of distribution of superficial lymphatic ducts. Enlargement of lymph nodes, pruritus and discharge can also be associated symptoms. Advanced cases also present with features of cellulitis. The most common cause of acute lymphangitis is Streptococcal infection after skin damage. <sup>[2,3]</sup> Non-infectious causes of lymphangitis are a poorly documented entity. Though arthropod-borne cases of superficial lymphangitis are documented,<sup>[4]</sup> leech bite as a cause of lymphangitis has been an under recognized entity.

Leeches segmented are hermaphrodite worms which live in fresh water. Being multi-segmented, each segment has different organs such as ganglions and testicles. There are two sucker parts which help the organism for creeping and adherence; the anterior one has three jaws including many teeth. <sup>[5]</sup> Usually the warm parts of the hosts are preferred and rhythmic contractions of the body of the organism helps in sucking the blood of the host. <sup>[6]</sup> The usual feeding is about 40 minutes and a leech can digest up to 15 mL of blood per feeding. Enzymes and microorganisms such as Aeromonas

## hydrophila and Pseudomonas hirudinia help in the digestive process. <sup>[7,8]</sup>

Leeches have been used for medicinal purposes dating back to ancient Egypt and beginning of civilization. The use of leech became so popular to the extent that the species became endangered in Europe in the early 19<sup>th</sup> century. However, the leech had lost its popularity by the end of 19<sup>th</sup> century as their therapeutic use fell out of favor with physicians and patients. There has been greater emphasis on emerging modern concepts of medicine. <sup>[9]</sup> Hirudo medicinalis and Hirudo verbana are the two species commonly used in medical field.<sup>[10]</sup> The recent rediscovery of medicinal leeches has been linked to maxillofacial and other microsurgeons. In the present era, leeches have been used to aid salvage of compromised venous engorged tissue, including free and pedicled flaps, amputated digits, ears and nasal tips. [11-13]

The costs of employing leech for come medicinal therapy do with complications too. Literature cites the rate of infection following leeching from 2.4% to 20%. <sup>[14,15]</sup> Aeromonas hydrophila and Aeromonas veronii biovar sobria constitute the intestinal flora of leech, aiding in [16] RBCs. Infectious digestion of complications have been documented in literature following leeching, commonest causative organism attributed being A hydrophila. <sup>[17]</sup> Other pathogens which have been isolated from wound infection following leech therapy are A sobria, <sup>[18]</sup> Serratia marscecens <sup>[19]</sup> and Vibrio fluvialis. <sup>[20]</sup> Even though hemorrhage following leech bite is a known complication following leech bite (both medicinal and non- medicinal), cases of ecchymoses and various skin lesions have also been documented.<sup>[21]</sup> In this article we present a series of five cases of lymphangitis following leech bite.

## **MATERIALS AND METHODS**

Observational study of five patients who presented to the Surgical outpatient department of a peripheral hospital over a

period of nine months from August 2018 to April 2019 was done. The patients included were diagnosed based on history of leech bite prior to onset of symptoms and classical presentation of reddish streaks over the skin extending proximally from the site of leech bite, with or without lymphadenopathy. All five patients were admitted to the hospital and observed till their symptoms resolved. The clinical and laboratory parameters, treatment modality and length of stay were recorded. The clinical parameters included age of the patient, comorbidities if any, site of leech bite, presenting symptoms and day of onset following bite. The laboratory parameters included basic hematology and biochemistry. The treatment undertaken was either intravenous or oral antibiotics with supportive care.

#### RESULTS

Tuble 1. Demographics		
Parameter	n=5	1
Mean Age (in years)	35.6	1
Mean delay in onset of symptoms (in days)	03	1
Symptoms		

Table 1. Demographics

%

Mean Age (in years)	35.6	-
Mean delay in onset of symptoms (in days)	03	-
Symptoms		
Erythematous streak over the skin	05	100
Localized reaction at the site of bite	02	40
Pain	05	100
Fever	01	20
Signs		
Lymph node enlargement	03	60
Average Length of hospital stay (in days)	05	-

Table 2: Laboratory parameters				
Parameter	n=5	%		
Leucocytosis	1	20		
Deranged Hepatic Profile	0	0		
Deranged Renal profile	0	0		
Deranged Blood Sugar	0	0		

Table 3: Treatment

Table 5. Treatment					
Modality	n=5	%	Average duration (in days)		
Intravenous Antibiotic	04	80	05		
Oral Antibiotic	01	20	05		
Analgesics	05	100	03		

## DISCUSSION

During the study period of nine months (August 2018 to April 2019), five patients were admitted with lymphangitis following leech bite. The age of patients ranged from 28 to 54 years with mean age being 35.6 years. The average delay in days of onset of symptoms following leech bite was three days. Four of them sustained leech bite along the lower limbs while one had the bite over right upper limb. The commonest symptoms were erythematous streak along the skin of the affected limb from the site of bite extending proximally and pain (n=5). The other symptoms were fever (20%) and local reaction at the site of leech bite (40%)(Table 1). Lymphadenopathy of the draining inguinal lymphnodes of the affected side was found in three patients. The laboratory parameters were more or less normal including hematology and biochemistry except one patient who had leukocytosis (Total Leucocyte Count 12500/cmm) (Table 2).

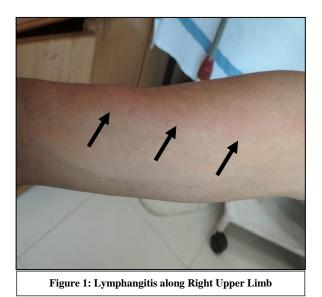

All five patients were admitted and managed with either intravenous antibiotics (80%) or oral antibiotics (20%) along with analgesics and supportive care. Antibiotics were given for a duration of five days. One patient who was given oral antibiotic had reported a week after leech bite and the symptoms had more or less subsided by the time he presented. All of them were given second generation Cephalosporins along with anaerobic cover. The analgesics for three days and stopped once patients were symptomatically better and the lymphangitis had started resolution (Table 3). The average length of hospital stay was five days.

## CONCLUSION

Leech bite causing infectious complications have been documented in literature and the same have been attributed commonly to A hydrophila in medicinal <sup>[17]</sup> Cases have been leech therapy. documented with leech bite causing palpable purpura and pruritus in Australian Rainforest, <sup>[22]</sup> the inciting agents being hirudin and histamine. described as Terrestrial leeches (Haemadipsidae) have also been identified as a vector of [23] trypanosomal infection. In an experimental study to identify the role of leeches as vectors for human and animal pathogens, 11 different species of bacteria, HIV and Hepatitis B virus were isolated from leeches. Protozoan parasites including Plasmodium have been found to survive inside the gut of leeches. The transmission in to humans are likely due to manipulation or squeezing the leeches while they are sucking blood. <sup>[24]</sup>

Lymphangitis attributed to leech bites, though not documented in literature is likely due to bacterial pathogens surviving inside the leech gut. It can also be attributed to secondary infection of the skin damaged by leech bite where in Streptococcus infection is one of the most common cause of lymphangitis. Studies in leech endemic areas will be required to identify the exact pathological mechanism in terms of isolation of the pathogen, biopsy of the site of bite, cultures and microscopic studies. Most of the cases may go under-reported owing to the fact that the lymphangitis might be self-resolving without any pharmacological treatment. It is imperative that detailed studies be carried out to throw light on to leeches being active carriers of infections so as to formalize treatment plans as well as develop precautionary measures to avoid transmission to humans.

#### REFERENCES

- Basaran K, Mercan ES, Datlı A, Ozel A. Traumatic acute lymphangitis in the upper extremity -. Hand Microsurg. 2014;3(3):70– 3.
- 2. Lee PK, Weinberg AN, Schwartz NM, Johnson RA: Pyodermas: Staphylococcus

aureus, Streptococcus and other grampositive bacteria; in Freedberg IM, Eisen AZ, Wolff K, et al (eds): Fitzpatrick's Dermatology in General Medicine. New York, McGraw-Hill, 2003, pp 2182–2207.

- Smego RA, Castiglia M, Asperilla MO. Lymphocutaneous syndrome. A review of non-sporothrix causes. Medicine (Baltimore). 1999 Jan;78(1):38–63.
- 4. Marque M, Girard C, Guillot B, Bessis D. Superficial lymphangitis after arthropod bite: a distinctive but underrecognized entity? Dermatol Basel Switz. 2008;217(3):262–7.
- Sig AK, Guney M, Uskudar Guclu A, Ozmen E. Medicinal leech therapy- an overall perspective. Integr Med Res. 2017 Dec 1;6(4):337–43.
- Eldor A, Orevi M, Rigbi M. The role of the leech in medical therapeutics. Blood Rev. 1996 Dec 1;10(4):201–9.
- Gileva OS, Mumcuoglu KY. Hirudotherapy. In: Grassberger M, Sherman RA, Gileva OS, Kim CMH, Mumcuoglu KY, editors. Biotherapy - History, Principles and Practice: A Practical Guide to the Diagnosis and Treatment of Disease using Living Organisms [Internet]. Dordrecht: Springer Netherlands; 2013 [cited 2019 Aug 2]. p. 31–76. Available from: https://doi.org/10.1007/978-94-007-6585-6\_3
- 8. Herlin C, Bertheuil N, Bekara F, Boissiere F, Sinna R, Chaput B. Leech therapy in flap salvage: systematic review and practical recommendations. Ann Chir Plast Esthet 2016;62:1–13.
- Whitaker IS, Rao J, Izadi D, Butler PE. Historical Article: Hirudo medicinalis: ancient origins of, and trends in the use of medicinal leeches throughout history. Br J Oral Maxillofac Surg. 2004 Apr;42(2):133– 7.
- 10. Siddall ME, Trontelj P, Utevsky SY, Nkamany M, Macdonald KS. Diverse molecular data demonstrate that commercially available medicinal leeches are not Hirudo medicinalis. Proc Biol Sci. 2007 Jun 22;274(1617):1481–7.
- Foucher G, Henderson HR, Maneau M, Marie M, Braun FM. Distal digital replantation: one of the best indicators for microsurgery. Int J Microsurgery 1981;3: 265-70.

- 12. Utley DS, Koch RJ, Goode RL. The failing flap in facial plastic and reconstructive surgery: role of the medicinal leech. Laryngoscope. 1998;108:1129–35.
- 13. Batchelor AGG, Davison P, Sully L. The salvage of congested skin flaps by the application of leeches. Br J Plast Surg 1984; 34:358-60.
- Lineaweaver WC, Hill MK, Buncke GM, Follansbee S, Buncke HJ, Wong RK, et al. Aeromonas hydrophila infections following use of medicinal leeches in replantation and flap surgery. Ann Plast Surg. 1992 Sep; 29(3):238–44.
- 15. Whitaker IS, Oboumarzouk O, Rozen WM, Naderi N, Balasubramanian SP, Azzopardi EA, et al. The efficacy of medicinal leeches in plastic and reconstructive surgery: a systematic review of 277 reported clinical cases. Microsurgery. 2012 Mar;32(3):240– 50.
- 16. Graf J. Symbiosis of Aeromonas veronii biovar sobria and Hirudo medicinalis, the medicinal leech: a novel model for digestive tract associations. Infect Immun. 1999 Jan; 67(1):1–7.
- 17. Maetz B, Abbou R, Andreoletti JB, Bruant-Rodier C. Infections following the application of leeches: two case reports and review of the literature. J Med Case Reports. 2012 Oct 25;6(1):364.
- Fenollar F, Fournier PE, Legre R. Unusual case of Aeromonas sobria cellulitis associated with the use of leeches. Eur J Clin Microbiol Infect Dis Off Publ Eur Soc Clin Microbiol. 1999 Jan;18(1):72–3.
- Pereira JA, Greig JR, Liddy H, Ion L, Moss AL. Leech-borne Serratia marcescens infection following complex hand injury. Br J Plast Surg. 1998 Dec;51(8):640–1.
- Varghese MR, Farr RW, Wax MK, Chafin BJ, Owens RM. Vibrio fluvialis wound infection associated with medicinal leech therapy. Clin Infect Dis Off Publ Infect Dis Soc Am. 1996 Apr;22(4):709–10.
- 21. Lok U, Bozkurt S, Okur M, Gulacti U, Hatipoglu S. A rare case of adverse effects caused by leech bite. Am J Case Rep. 2013 Jun 7;14:191–3.
- 22. Seiverling EV, Khalsa A, Ahrns HT. Pruritis and palpable purpura from leeches in the Australian Rainforest. IDCases. 2014 Jan 1;1(2):9–11.
- 23. Hamilton PB, Stevens JR, Gidley J, Holz P, Gibson WC. A new lineage of

trypanosomes from Australian vertebrates and terrestrial bloodsucking leeches (Haemadipsidae). Int J Parasitol. 2005 Apr 1;35(4):431–43.

24. Nehili M, Ilk C, Mehlhorn H, Ruhnau K, Dick W, Njayou M. Experiments on the possible role of leeches as vectors of animal and human pathogens: a light and electron microscopy study. Parasitol Res. 1994; 80(4):277–90.

How to cite this article: Kumar MA, Joseph J. Leech bite and lymphangitis: an unknown or under-reported entity? International Journal of Science & Healthcare Research. 2019; 4(3): 151-155.

\*\*\*\*\*